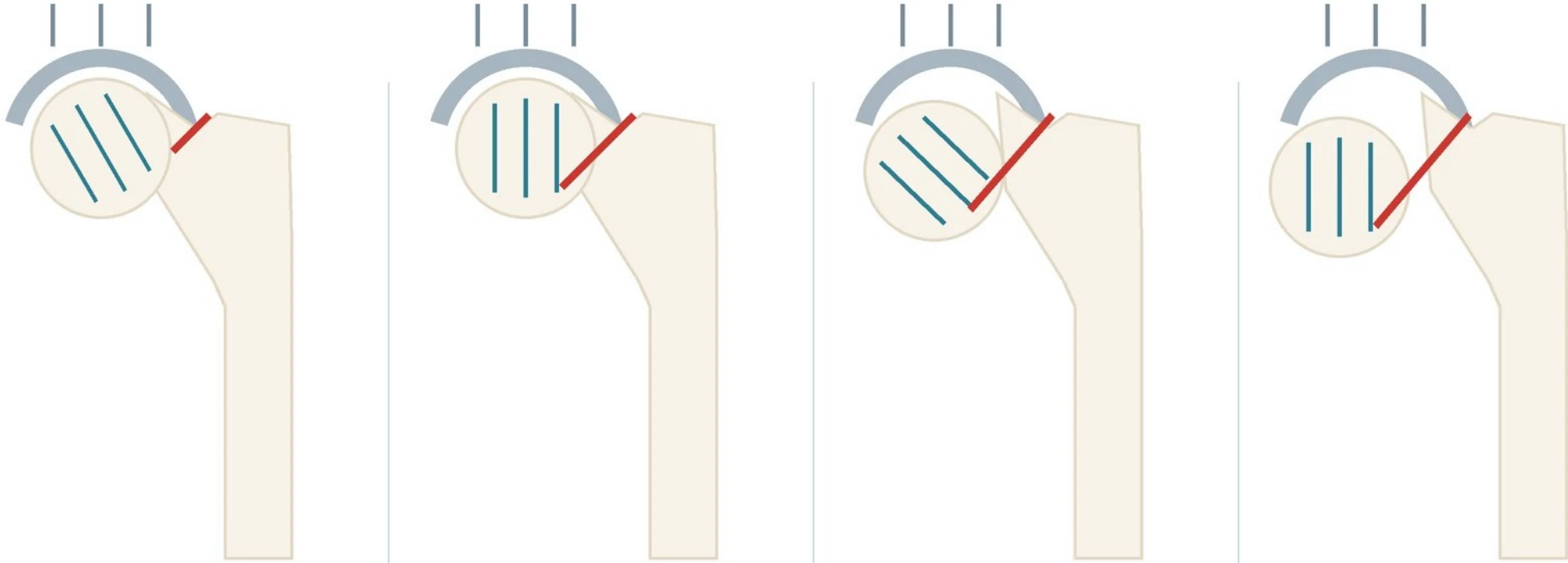
Garden Classification

Subcapital femoral neck fracture · degree of displacement



Type I

Incomplete
valgus impacted

Type II

Complete
NOT displaced

Type III

Complete
partly displaced

Type IV

Complete
FULLY displaced

Look at the trabeculae (blue lines): in type IV they run parallel to the acetabular ones again

I-II (non-displaced) → fixation · III-IV (displaced) → arthroplasty in the elderly